CARCINOMA DEL RETTO fase pre-chirurgica

Versione N° 1 del 01/12/2017

Dott. L. Dottorini



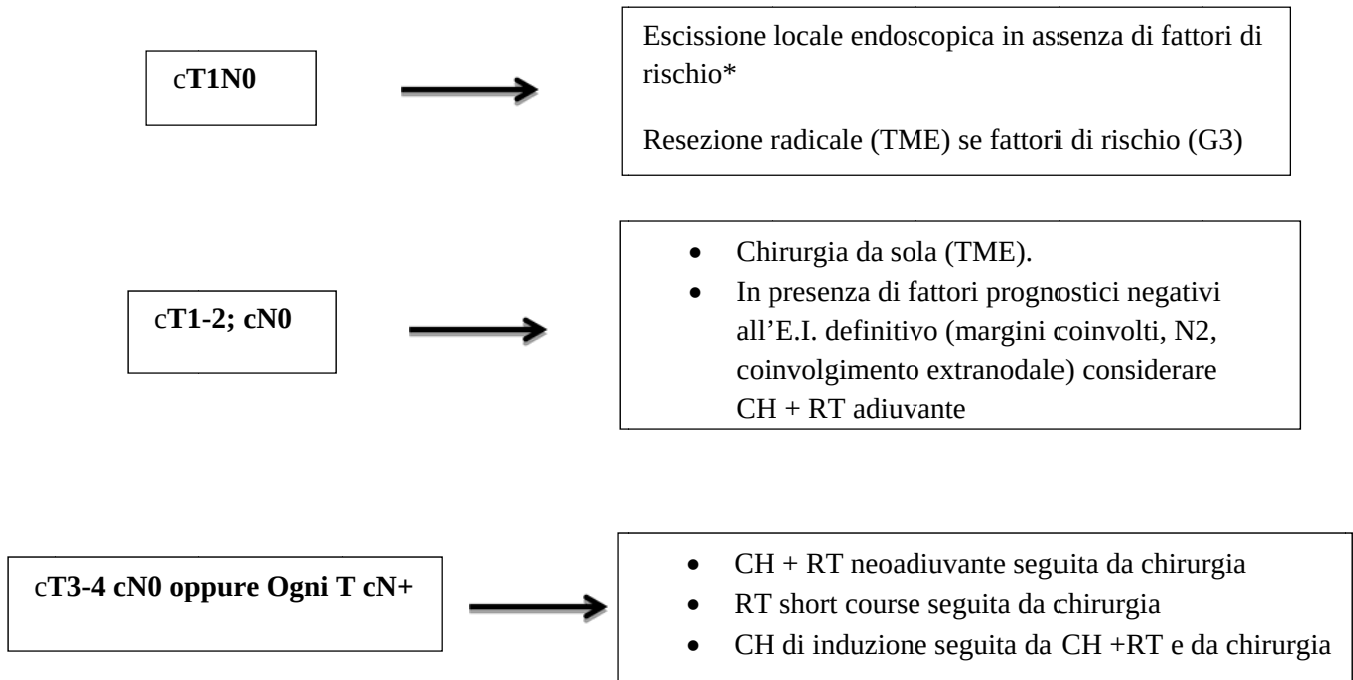

CARCINOMA DEL RETTO terapia adiuvante



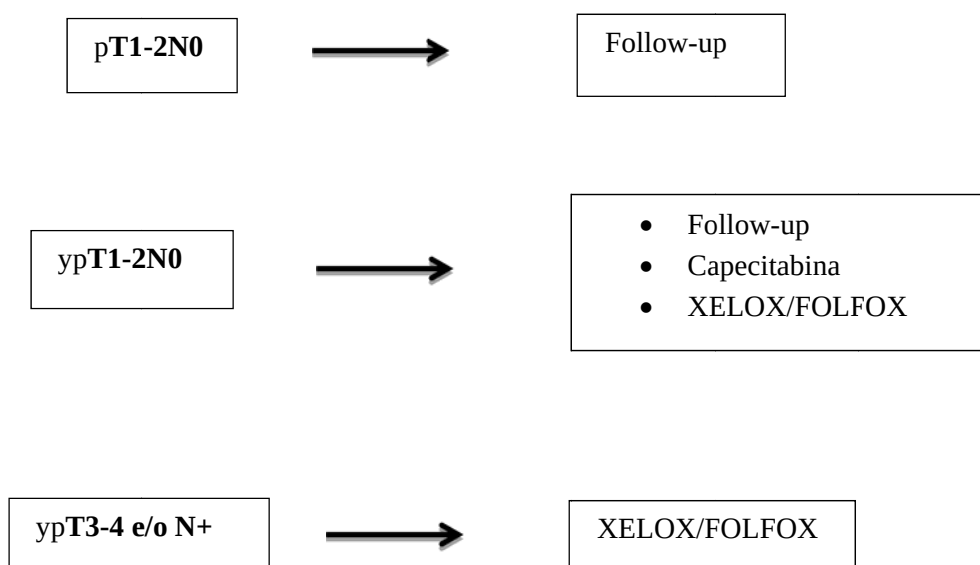

* Margini coinvolti, N2, G3, coinvolgimento extranodale